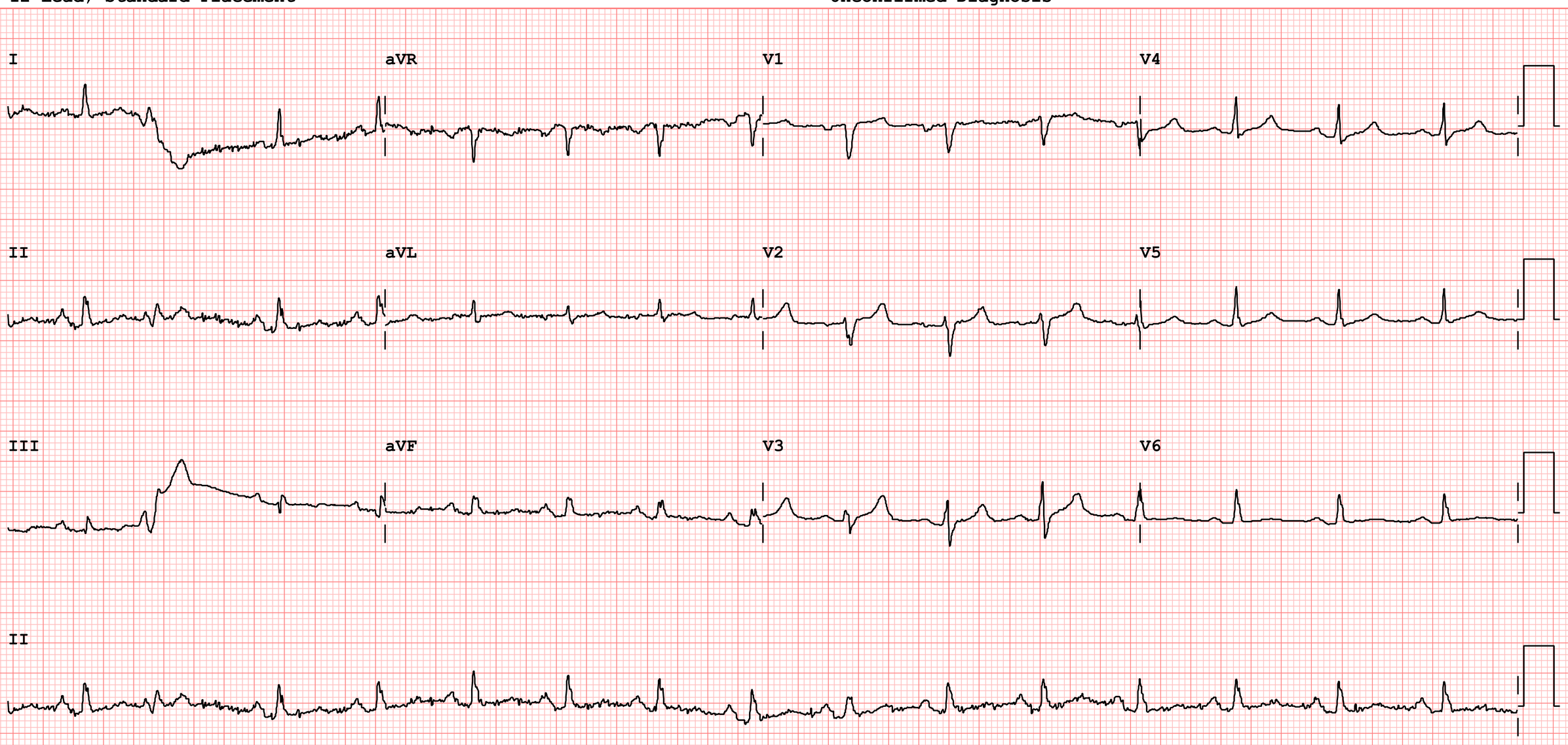
VOMA RAJYALAXMI 17/09/2020 14:54:25

62 Years Female SRINIVASA HEART CENTRE,HNK,WGL.

Rate	94	. SINUS RHYTHM.....normal P axis, V-rate 50- 99
RR	638	. VENTRICULAR PREMATURE COMPLEX.....V complex w/ short R-R interval
PR	165	. LOW VOLTAGE, EXTREMITY AND PRECORDIAL LEADS.....extremity<0.5mV, precordial<1.0mV
QRSD	90	
QT	350	
QTcB	438	
QTcF	407	
--AXIS--		
P	54	
QRS	41	
T	20	

- BORDERLINE ECG -

12 Lead; Standard Placement Unconfirmed Diagnosis



Device: Speed: 25 mm/sec Limb: 10 mm/mV Chest: 10.0 mm/mV F 60~ 0.15-150 Hz 100B CL P?